https://jlabphy.org/



Original Article

Journal of Laboratory Physicians



Article in Press

Observation of matrix metalloproteinase-9 levels in patients with neurocysticercosis at a tertiary care super specialty institute in North India

Nikhil Raj¹, Manorama Yadav¹, Manodeep Sen¹, Anupam Das¹, Jyotsna Agarwal¹, Ajai Kumar Singh²

¹Department of Microbiology, ²Department of Neurology, Dr. Ram Manohar Lohia Institute of Medical Sciences, Lucknow, Uttar Pradesh, India.

*Corresponding author:

Manodeep Sen, Department of Microbiology, Dr. Ram Manohar Lohia Institute of Medical Sciences, Lucknow, Uttar Pradesh, India.

sen_manodeep6@yahoo.com

Received: 03 September 2024 Accepted: 15 February 2025 EPub Ahead of Print: 24 March 2025 Published:

DOI 10.25259/JLP_206_2024

Quick Response Code:



ABSTRACT

Objectives: Elevated levels of matrix metalloproteinase-9 (MMP-9) in both serum and cerebrospinal fluid have been observed in patients diagnosed with cysticercus granuloma. These elevated levels significantly contribute to the onset of symptoms, such as active seizures, in patients with neurocysticercosis (NCC). This study aimed to compare and correlate MMP-9 levels between NCC cases and control subjects.

Materials and Methods: In this prospective case-control study, 45 symptomatic cases of NCC and 30 controls were enrolled. Serum MMP-9 levels were measured using a commercially procured enzymelinked immunosorbent assay kit (QayeeBio, Shanghai, China) in all collected serum samples, following the manufacturer's instructions.

Statistical analysis: Data were presented as mean \pm standard deviation (SD), frequencies, and percentages. Chi-square and unpaired *t*-tests were used for comparisons, while receiver operating curve analysis was performed to assess diagnostic accuracy metrics, with a significance threshold of P < 0.05.

Results: The mean age of cases and controls was 31.20 ± 11.98 years and 55.40 ± 9.80 years, respectively. The mean \pm SD values of MMP-9 were significantly higher in NCC cases (13.42 ± 5.70 ng/mL) compared to controls (8.49 ± 4.21 ng/mL) (P < 0.00001). At a cutoff of >10 ng/mL, serum MMP-9 levels correctly identified 73.3% of the 45 confirmed NCC cases (33/45; sensitivity) and correctly excluded 63.3% of the 30 controls (19/30; specificity). This threshold resulted in a positive predictive value of 75.0% and a negative predictive value of 61.3%.

Conclusions: MMP-9 demonstrated the ability to distinguish NCC cases from controls with a sensitivity of >73% and may serve as a marker for predicting and diagnosing symptomatic NCC. However, due to its moderate sensitivity and specificity, MMP-9 should not be used as a standalone diagnostic marker. Instead, it may complement existing serological and imaging tools to diagnose NCC.

Keywords: Enzyme-linked immunosorbent assay, Metalloproteinases-9, Neurocysticercosis, Seizure, Taenia solium

INTRODUCTION

Neurocysticercosis (NCC) is a central nervous system (CNS) infection caused by the larval stage of the tapeworm *Taenia solium*.^[1] It is the most prevalent infectious cause of acquired epilepsy in developing countries and occurs when parasite eggs are ingested.^[2] According to the World Health Organization, an estimated 2.5–8.3 million cases of NCC occur annually, with a disability-adjusted

This is an open-access article distributed under the terms of the Creative Commons Attribution-Non Commercial-Share Alike 4.0 License, which allows others to remix, transform, and build upon the work non-commercially, as long as the author is credited and the new creations are licensed under the identical terms. ©2025 Published by Indian Association of Laboratory Physicians

life year burden of 2.8 million.^[3] NCC has a diverse clinical presentation and is a slowly progressive disease, most commonly manifesting as active seizures.^[4] The severity of symptoms is influenced by the extent of inflammation in the host brain.^[5]

With advancements in imaging techniques and increased accuracy of serological testing, the diagnosis of NCC has significantly improved over the past two decades. In most cases, an accurate diagnosis can be achieved through a combination of immunodiagnostic and radiological tests. NCC lesions can be correctly recognized using computed tomography (CT) and magnetic resonance imaging (MRI). However, differentiating NCC from other brain lesions, such as gliomas, tuberculomas, and hydatid cysts, can present diagnostic challenges.^[6]

The most effective serological test currently available for the diagnosis of NCC is the enzyme-linked immunoelectrotransfer blot (EITB) assay, which has a sensitivity of 98% and a specificity of 100%.^[7] The EITB assay does not confirm the presence of an active infection; rather, it detects antibodies against the larval antigen. A positive result may occur in individuals previously exposed to the parasite antigen, those who have already undergone treatment, or those with cysts located outside the CNS.^[8] Alternative methods for detecting T. solium antibodies, such as the enzyme-linked immunosorbent assay (ELISA), which uses crude or refined parasite antigen lysates with immunoglobulin G (IgG) as the target immunoglobulin, generally have lower specificity and sensitivity compared to the EITB assay.^[9] Antigen detection aids in diagnosing NCC, as the antigen ELISA (Ag-ELISA) detects larval antigens in the bloodstream, making it more likely to identify individuals with an active infection. Ag-ELISA, however, cannot be used for diagnosing calcific lesions and has a low sensitivity, ranging from 72% to 86%.[8]

The multi-domain endopeptidases known as matrix metalloproteinases (MMPs) are produced by inflammatory cells, including neutrophils, astrocytes, microglia, and monocytes.^[10] MMP-9 is a zinc-dependent enzyme involved in extracellular matrix degradation and blood-brain barrier (BBB) disruption, playing a significant role in the pathogenesis and progression of various neurological infections, including bacterial, viral, and parasitic diseases.^[11]

In bacterial meningitis and tuberculous meningitis, elevated MMP-9 levels contribute to BBB permeability, inflammatory cell infiltration, and neuronal damage.^[12,13] Similarly, in viral infections such as human immunodeficiency virus-associated neurological disorders, MMP-9 dysregulation exacerbates neuroinflammation and disease progression.^[14] In parasitic infections, MMP-9 plays a detrimental role in NCC by increasing BBB permeability and inflammation; in Toxoplasma gondii infection by facilitating leukocyte migration into the CNS; in Acanthamoeba infections by

altering MMP-9/tissue inhibitor of metalloproteinases balance leading to neuronal damage and in leishmaniasis by enabling CNS infiltration of parasites and immune cells.^[15-18]

Studies have demonstrated that levels of MMP-9 in serum and cerebrospinal fluid (CSF) are significantly elevated in symptomatic NCC patients and play a crucial role in the development of symptoms, such as active seizures.^[19] MMP-9 can be used as a potential marker for NCC due to its critical role in inflammation, tissue remodeling, and the breakdown of the extracellular matrix, processes that are highly relevant in the pathogenesis of NCC.^[10] With this background, this study was conducted to estimate, compare, and correlate MMP-9 levels in NCC cases and control.

MATERIALS AND METHODS

This was a one-year (September 2020–September 2021) prospective case-control research study conducted in the Neurology and Microbiology departments of the Dr. Ram Manohar Lohia Institute of Medical Sciences in Lucknow. The study was approved by the Dr. Ram Manohar Lohia Institute of Medical Sciences (Dr. RMLIMS), Lucknow Institutional Ethics Committee, as per the approval letter reference number RMLIMS/IEC/74/18 dated January 2, 2019.

For a prevalence of 13% with a 90% confidence level and a 10% margin of error, a sample size of 31 was calculated.^[20] A total of 45 symptomatic cases of NCC fulfilling the revised Del Brutto's criteria as shown in Table 1, and 30 controls with non-infectious neurological conditions, without any clinicalradiological evidence of NCC and negative for cysticercus IgG serology, were enrolled in this study, as shown in Figure 1. Radiological scans were used to diagnose NCC based on the revised diagnostic criteria suggested by Del Brutto et al.[21] Adequate clinical details were collected, including age, sex, presenting clinical features, duration and course of symptoms, operative details, and clinical-radiological findings. Blood samples were aseptically obtained from all enrolled participants and stored at -80°C until needed. Inclusion criteria for NCC cases included age ≥18 years, presence of clinical features such as headache or seizures, CT/MRI evidence of NCC lesions, and fulfillment of the revised Del Brutto's criteria, while exclusion criteria included other CNS infections, prior NCC treatment, and inadequate clinical data.

Controls were selected based on the inclusion criteria of age ≥ 18 years, presence of non-infectious neurological conditions, absence of clinical or radiological evidence of NCC, and negative cysticercus IgG serology. The exclusion criteria for controls included a history of parasitic infections and the presence of other causes of space-occupying lesions, which were ruled out by appropriate clinical and radiological findings. These included conditions such as Toxoplasmosis (radiologically presenting as multiple ring-enhancing

Table 1: Revised diagnostic criteria for NCC.					
Category	Criteria				
A) Absolute criteria					
1. Histological evidence	Biopsy of a brain or spinal cord lesion showing scolex with suckers and hooks, or parasitic membranes.				
2. Imaging confirmation	Cystic lesions showing the scolex as hole-with-dot on CT or MRI.				
3. Ophthalmologic finding	Direct visualization of subretinal parasites by funduscopic examination.				
B) Major criteria					
1. Neuroimaging suggestive of NCC	Cystic lesions without a scolex, single or multiple ring/nodular enhancing lesions, and parenchyma round calcifications.				
2. Serology	Positive serum enzyme-linked immunoelectrotransfer blot (EITB) assay for detection of antibodies to <i>T. solium</i> glycoprotein antigens.				
3. Spontaneous lesion resolution	Small single enhancing lesions resolving without treatment.				
4. Treatment response	Resolution of intracranial cystic lesions after therapy with albendazole or praziquantel.				
C) Minor criteria					
1. Compatible neuroimaging findings	Hydrocephalus, leptomeningeal enhancement, multiple filling defects, ventricular cysts, ependymitis, and arachnoiditis.				
2. Clinical signs	Seizures, focal neurologic deficits, increased intracranial pressure, and intellectual deterioration.				
3. CSF findings	Positive CSF ELISA for anticysticercal antibodies or cysticercal antigens.				
4. Evidence outside CNS	Presence of cysticercosis in other tissues.				
D) Epidemiologic criteria					
1. Endemic exposure	Living in or originating from a cysticercosis-endemic region.				
2. Travel history	Frequent travel to endemic areas.				
3. Household exposure	Close contact with a person with <i>T. solium</i> infection.				
E) Revised degrees of diagnostic cert	tainty				
1. Definitive Diagnosis	Presence of one absolute criterion OR two major plus one minor and one epidemiologic criterion.				
2. Probable Diagnosis	Presence of one major plus two minor criteria OR one major plus one minor and one epidemiologic criterion OR three minor plus one epidemiologic criterion.				

immunosorbent assay, CNS: Central nervous system, T. solium: Taenia solium

lesions with edema, often located in the basal ganglia or corticomedullary junction), tuberculoma (characterized by single or multiple well-defined, ring-enhancing lesions with central necrosis, typically located in the parenchyma or periventricular region), and fungal infections which typically appear as multiple poorly defined, non-enhancing lesions or singular large lesions with central necrosis and irregular borders, often in immunocompromised individuals.

An ELISA kit for *T. solium* IgG (DRG International Inc., New Jersey, USA) was utilized to detect anti-cysticercus IgG antibodies in all collected sera, adhering to the manufacturer's instructions. For observing the serum levels of MMP-9, a commercially procured ELISA kit (QayeeBio, Shanghai, China) was employed in all the collected sera following manufacturer instructions. A single-blind test procedure was used for analyzing the serum samples. Those doing the various tests on the specimens were unaware of their origins, including whether they came from patients or control participants.

Statistical analysis

The findings were presented as mean \pm standard deviation (SD), frequencies, and percentages. Categorical variables were compared using the Chi-square test, while the unpaired *t*-test was employed to compare continuous variables. Receiver operating curve (ROC) analysis included calculations of the area under the curve, sensitivity, specificity, positive predictive value (PPV), negative predictive value (NPV), and their corresponding 95% confidence intervals (CIs). *P* < 0.05 was considered significant. The Statistical Package for the Social Sciences version 21.0 (IBM Inc., Chicago, USA) was used for all analyses.

RESULTS

The mean age of cases and controls was 31.20 ± 11.98 and 55.40 ± 9.80 years, respectively. Out of the 45 cases included in this study, 26 (58%) were male and 19 (42%) were female,

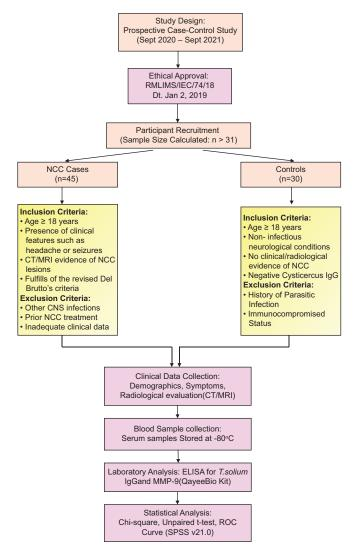

Figure 1: Flowchart of samples processed in this study. CT: Computed tomography, MRI: Magnetic resonance imaging, NCC: Neurocysticercosis, CSF: Cerebrospinal fluid, ELISA: Enzyme-linked immunosorbent assay, CNS: Central nervous system, MMP-9: Matrix metalloproteinases-9, IgG: Immunoglobulin G, *T. solium: Taenia solium*, ROC: Receiver Operating Characteristic, SPSS: Statistical Package for the Social Sciences

whereas out of 30 controls, 17 (58%) were male and 13 (42%) were female. All the symptomatic cases have a history of either headache (24%), seizures (62%), or both (14%). In this study, the granular nodular lesions with inflammation and perilesional edema were seen in the majority, that is, 23 (51%) cases, and calcification around the cyst was present in 15 (33.3%) cases. Out of 45 cases of NCC, 30 had probable diagnostic certainty (67%), and 15 had definite diagnostic certainty (33%) as per Del Brutto's criteria. The demographic and clinical profile of the cases included in this study is shown in Table 2.

Serial No.	Characteristic	Cases <i>n</i> (%)		
1	Gender			
	Male	26 (58)		
	Female	19 (42)		
2	Place of residence			
	Rural	21 (47)		
	Urban	24 (53)		
3.	Clinical features			
	Headache	11 (24)		
	Seizure	28 (62)		
	Headache and seizure	6 (14)		
1.	Dietary habit			
	Vegetarian	22 (49)		
	Non-vegetarian	23 (51)		
5.	Basic sanitary habit			
	Open field defecation	12 (27)		
	Sanitary latrine	33 (73)		
5.	History of passing Taenia s	History of passing Taenia segment in stool		
	Yes	0		
	No	45 (100)		
7.	Prior antibiotic/anthelmintic use			
	Yes	0		
	No	45 (100)		
3.	Radiology suggestive of NC	CC*		
	Yes	26 (58)		
	No	19 (42)		
).	Perilesional edema			
	Present	23 (51)		
	Absent	22 (49)		
10.	Calcification around cyst			
	Present	15 (33)		
	Absent	30 (67)		
11.	T. solium IgG ELISA			
	Positive	7 (16)		
	Negative	38 (84)		
12.	Degree of diagnostic certainty as per Del Brutto's criteria			
	Probable	30 (67)		
	Definite	15 (33)		

A ROC curve was generated to compare the mean \pm SD values MMP-9 in NCC cases and controls, as shown in Figure 2. The mean \pm SD values of MMP-9 were significantly higher (P < 0.00001) in NCC cases (13.42 \pm

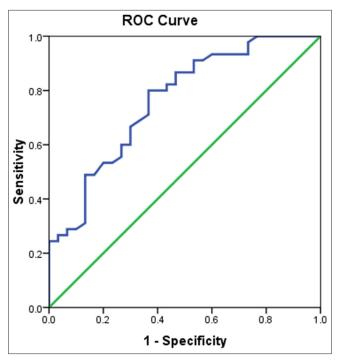

Figure 2: Receiver operating characteristics curve comparing the matrix metalloproteinase-9 level between cases and controls. ROC: Receiver operating characteristic, Green line: Reference line, Blue line: Matrix metalloproteinase-9

Table 3: The diagnostic value of serum human MMP-9 level in

differentiating cases from controls.						
Serum human MMP-9 level cutoff	Cases		Controls			
	No.	%	No.	%		
>10.00 ng/mL	33	73.3	11	36.7		
≤10.00 ng/mL	12	26.7	19	63.3		
Total	45	100	30	100		
Parameter	Diagnostic value					
AUC	0.76 (0.65-0.87)					
Sensitivity	73.3 (60.4-86.3)					
Specificity	63.3 (46.1-80.6)					
PPV	75.0 (62.2-87.8)					
NPV	61.3 (44.1–78.4)					
MMP-9: Matrix Metalloproteinases-9, AUC: Area under the curve, PPV: Positive predictive value, NPV: Negative predictive value						

5.70 ng/mL) compared to healthy controls $(8.49 \pm 4.21 \text{ ng/mL})$. The area under the curve (95% CI) was 0.76 (0.65-0.87), at a cutoff of >10 ng/mL, serum MMP-9 levels correctly identified that 73.3% of the 45 confirmed NCC cases (33/45; sensitivity) and correctly excluded 63.3% of the 30 controls (19/30; specificity). This threshold resulted in a PPV of 75.0% and an NPV of 61.3%. The diagnostic values of serum human MMP-9 levels in cases from controls are shown in Table 3.

DISCUSSION

NCC has a diverse clinical presentation and is a slowly progressive disease, with active seizures being the most common manifestation. In this study, seizures were the most common clinical feature, observed in the majority (75%) of cases, which is in agreement with several previous studies reporting a high rate of epilepsy among symptomatic NCC patients, ranging from 70% to 90%.^[22-24]

In this study, we observed that 22 (49%) cases were vegetarian, so we can say that both vegetarians and non-vegetarians are vulnerable to acquiring NCC. Studies have shown that consuming improperly cleaned raw or undercooked vegetables or salad is associated with an increase in the chance of getting infection with *T. solium* eggs.^[25] Active case finding, detection of carriers, and treatment of both cases and carriers are necessary for the prevention of NCC.

In this study, radiology suggestive of NCC was present in 26 (57.8%) cases. Neuroimaging with contrast-enhanced computerized tomography or MRI is the cornerstone of NCC diagnosis. CT and MRI scans nearly always show the presence of NCC lesions; however, there may be diagnostic challenges in distinguishing NCC from other brain lesions, such as gliomas, hydatid cysts, tuberculomas, and other parasitic cysts.

In the present study, *T. solium* IgG ELISA was positive in only 7 (15.6%) cases, which could be due to the poor efficacy and performance of ELISA and other serological test for diagnosis of NCC, as shown by Proaño-Narvaez *et al.* in their study.^[26] The efficacy of serological tests is influenced by the quantity and nature of lesions, with greater sensitivity observed in individuals with multiple lesions compared to those with a solitary cyst. Conversely, individuals with calcified cysts tend to exhibit lower sensitivity, as noted in Garcia *et al.*'s research.^[27] The limited commercial availability and high cost of immunological tests when available are major obstacles to their application in clinical settings.

In this study, we found that serum MMP-9 level was significantly higher (P < 0.00001) among cases (13.42 ± 5.70 ng/mL) compared to controls (8.49 ± 4.21 ng/mL), which was in accordance with an Indian study done by Verma et al. on 36 symptomatic patients with active seizures and 37 controls where they reported a significantly higher (P < 0.001) concentration of MMP-9 in symptomatic cases compared to control.^[28] In this study, serum MMP-9 level of >10 ng/ mL correctly predicted NCC in 73.3% of NCC cases with a specificity of 63.3%. Studies done by Alvarez and Teale have shown that MMPs play a crucial role in the pathophysiology of numerous CNS infections, including the NCC murine model.^[29,30] MMP-9 is known to contribute significantly to the disruption of the BBB, facilitating the extravasation of monocytes and T lymphocytes into the CNS.^[31] Increased MMP-9 levels in symptomatic NCC patients may explain the

high frequency of seizures in the cases enrolled in this study. Similarly, Wilczynski *et al.* found that MMP-9 is responsible for repeated epileptic attacks in animal models.^[32]

When comparing the sensitivity of MMP-9 ELISA with other diagnostic methods for NCC, several recent studies highlight the variability and strengths of alternative tests. The EITB demonstrates high sensitivity (81.1-100%) for detecting parenchymal active multiple cysts, although sensitivity drops significantly for single cysts (<62.6%).^[33] Polymerase chain reaction (PCR) is a highly specific method that can detect T. solium DNA in CSF, serum, or tissue samples. According to Carpio et al., PCR had a sensitivity of 72.2% and a specificity of 100.0%.^[34] Similarly, Yera et al. reported a sensitivity and specificity of 83.3% and 100% for PCR assay detecting NCC.^[35] In comparison to other diagnostic methods, MMP-9 ELISA's sensitivity of 73.3% places it in a similar sensitivity range. Thus, MMP-9 ELISA could serve as an adjunctive diagnostic tool, particularly for cases where conventional methods are inconclusive or difficult to access, offering additional insights into the pathophysiological mechanisms of NCC. Combining it with other diagnostic techniques could improve overall diagnostic accuracy, particularly in areas where neuroimaging or serology are less feasible.

Studies have demonstrated that higher serum MMP-9 levels correlate with symptomatic NCC, suggesting a link between MMP-9 activity and disease severity.^[15,28] Furthermore, dynamic contrast-enhanced MRI evaluations have revealed that MMP-9 levels vary across different stages of NCC, being most pronounced in the colloidal stage and least in the calcified stage.^[36] This variability underscores the potential of MMP-9 as a biomarker for disease progression. Monitoring MMP-9 levels provides valuable insights into treatment efficacy and the risk of long-term neurological sequelae, facilitating more personalized therapeutic strategies.

MMP-9 levels could be measured early alongside standard serological tests to identify active NCC cases, particularly in patients with inconclusive imaging or negative serology. In cases where NCC is suspected but radiological or serological results are ambiguous, elevated MMP-9 could help confirm the diagnosis and differentiate it from other conditions such as gliomas, tuberculomas, or hydatid cysts. In addition, as MMP-9 correlates with disease severity and inflammation, it could be used to monitor disease progression or response to treatment, especially in cases with multiple cysts or active inflammation, where tracking BBB disruption is crucial.

Limitations of the study

This study has several limitations, including its singlecenter, hospital-based design with a limited sample size. Serum MMP-9 levels were assessed only at baseline, without evaluation at different time points or correlation with symptom resolution. Age differences between cases and controls were not adjusted due to the small sample size, which may influence MMP-9 levels. In addition, the control group included non-infectious neurological cases, some of which could inherently alter MMP-9 levels.

CONCLUSIONS

In this study, we observed that serum MMP-9 was capable of discriminating NCC cases from controls with a sensitivity and specificity of 73 and 63%, respectively. While MMP-9 may have potential diagnostic value, its moderate sensitivity and specificity suggest it should not be used as a standalone marker. Instead, it could complement existing serological and imaging tools to improve NCC diagnosis. Further research is necessary to validate these results, ascertain the significance of serum MMP-9 as both a prognostic and diagnostic biomarker in NCC, and explore alternative markers in larger, multicenter studies.

Author contribution: NR and MY: Contributed to the study design, literature search, manuscript preparation, editing, and review; MS and AD: Provided intellectual content definition and performed data analysis; AKS: Was responsible for data acquisition; JA: Contributed to the study design and manuscript editing.

Ethical approval: The research/study was approved by the Institutional Review Board at Dr. Ram Manohar Lohia Institute of Medical Sciences, Lucknow, number RMLIMS/IEC/74/18, dated January 2, 2019.

Declaration of patient consent: The authors certify that they have obtained all appropriate patient consent.

Financial support and sponsorship: Nil.

Conflicts of interest: There are no conflicts of interest.

Use of artificial intelligence (AI)-assisted technology for manuscript preparation: The authors confirm that they have used artificial intelligence (AI)-assisted technology for assisting in the writing or editing of the manuscript or image creations.

REFERENCES

- 1. Garcia HH, Gonzalez AE, Gilman RH. *Taenia solium* cysticercosis and its impact in neurological disease. Clin Microbiol Rev 2020;33:e00085-19.
- 2. Devi KR, Borbora D, Upadhyay N, Goswami D, Rajguru SK, Narain K. Neurocysticercosis in patients with active epilepsy in the tea garden community of Assam, Northeast India. Sci Rep 2021;11:7433.
- 3. Taeniasis/cysticercosis. Available from: https://www.who. int/news-room/factsheets/detail/taeniasis-cysticercosis [Last accesed 2024 Sep 01].
- 4. Herrick JA, Bustos JA, Clapham P, Garcia HH, Loeb JA; Cysticercosis Working Group in Peru. Unique characteristics of epilepsy development in neurocysticercosis. Am J Trop Med Hyg 2020;103:639-45.
- 5. Gripper LB, Welburn SC. The causal relationship between neurocysticercosis infection and the development of epilepsy a systematic review. Infect Dis Poverty 2017;6:31.

- 6. Rajshekhar V. Neurocysticercosis: Diagnostic problems and current therapeutic strategies. Indian J Med Res 2016;144:319-26.
- 7. Wilson M, Bryan RT, Fried JA, Ware DA, Schantz PM, Pilcher JB, *et al.* Clinical evaluation of the cysticercosis enzyme-linked immunoelectrotransfer blot in patients with neurocysticercosis. J Infect Dis 1991;164:1007-9.
- 8. Garcia HH, Nash TE, Del Brutto OH. Clinical symptoms, diagnosis, and treatment of neurocysticercosis. Lancet Neurol 2014;13:1202-15.
- Diwan AR, Coker-Vann M, Brown P, Subianto DB, Yolken R, Desowitz R, *et al.* Enzyme-linked immunosorbent assay (ELISA) for the detection of antibody to cysticerci of *Taenia solium.* Am J Trop Med Hyg 1982;31:364-9.
- 10. Bruschi F, Pinto B. The Significance of matrix metalloproteinases in parasitic infections involving the central nervous system. Pathogens 2013;2:105.
- 11. Lee HS, Kim WJ. The role of matrix metalloproteinase in inflammation with a focus on infectious diseases. Int J Mol Sci 2022;23:10546.
- 12. Barnacle JR, Davis AG, Wilkinson RJ. Recent advances in understanding the human host immune response in tuberculous meningitis. Front Immunol 2024;14:1326651.
- 13. Yang R, Wang J, Wang F, Zhang H, Tan C, Chen H, *et al.* Bloodbrain barrier integrity damage in bacterial meningitis: The underlying link, mechanisms, and therapeutic targets. Int J Mol Sci 2023;24:2852.
- 14. Xing Y, Shepherd N, Lan J, Li W, Rane S, Gupta SK, *et al.* MMPs/ TIMPs imbalances in the peripheral blood and cerebrospinal fluid are associated with the pathogenesis of HIV-1-associated neurocognitive disorders. Brain Behav Immun 2017;65:161-72.
- 15. Lalla RS, Garg RK, Malhotra HS, Jain A, Verma R, Pandey CM, *et al.* Cytokines, MMP-2, and MMP-9 levels in patients with a solitary cysticercus granuloma. Neurol India 2015;63:190-6.
- Hashemi S, Saadat P, Gorgani-Firouzjaee T, Ferdosi-Shahandashti E, Jafarzadeh J. Potential genetic polymorphism of matrix metalloproteinase (MMP)-9 in Iranian migraine patients with *Toxoplasma gondii* infection. Parasitol Res 2024;123:140.
- 17. Łanocha-Arendarczyk N, Baranowska-Bosiacka I, Gutowska I, Kolasa-Wołosiuk A, Kot K, Łanocha A, *et al.* The Activity of matrix metalloproteinases (MMP-2, MMP-9) and their tissue inhibitors (TIMP-1, TIMP-3) in the cerebral cortex and hippocampus in experimental acanthamoebiasis. Int J Mol Sci 2018;19:4128.
- Maia CS, Monteiro MC, Gavioli EC, Oliveira FR, Oliveira GB, Romão PR. Neurological disease in human and canine leishmaniasis--clinical features and immunopathogenesis. Parasite Immunol 2015;37:385-93.
- Wang Q, Lin Z, Yao C, Liu J, Chen J, Diao L. Meta-analysis of MMP-9 levels in the serum of patients with epilepsy. Front Neurosci 2024;18:1296876.
- 20. Rajshekhar V, Raghava MV, Prabhakaran V, Oommen A, Muliyil J. Active epilepsy as an index of the burden of neurocysticercosis in Vellore district, India. Neurology 2006;67:2135-9.
- 21. Del Brutto OH, Nash TE, White AC, Rajshekhar V, Wilkins PP, Singh G, *et al.* Revised diagnostic criteria for neurocysticercosis. J Neurol Sci 2017;372:202-10.
- 22. Monteiro L, Almeida-Pinto J, Stocker A, Sampaio-Silva M. Active neurocysticercosis, parenchymal and extraparenchymal: A study of 38 patients. J Neurol 1993;241:15-21.

- 23. Sáenz B, Ruíz-Garcia M, Jiménez E, Hernández-Aguilar J, Suastegui R, Larralde C, *et al.* Neurocysticercosis: Clinical, radiologic, and inflammatory differences between children and adults. Pediatr Infect Dis J 2006;25:801-3.
- 24. Monteiro L, Coelho T, Stocker A. Neurocysticercosis--a review of 231 cases. Infection 1992;20:61-5.
- 25. Jansen F, Dorny P, Gabriël S, Dermauw V, Johansen MV, Trevisan C. The survival and dispersal of *Taenia* eggs in the environment: What are the implications for transmission? A systematic review. Parasit Vectors 2021;14:88.
- Proaño-Narvaez JV, Meza-Lucas A, Mata-Ruiz O, García-Jerónimo RC, Correa D. Laboratory diagnosis of human neurocysticercosis: Double-blind comparison of enzymelinked immunosorbent assay and electroimmunotransfer blot assay. J Clin Microbiol 2002;40:2115-8.
- 27. Garcia HH, Rodriguez S, Gilman RH, Gonzalez AE, Tsang VC, Peru for the CWG. Neurocysticercosis: Is serology useful in the absence of brain imaging? Trop Med Int Health 2012;17:1014-8.
- 28. Verma A, Prasad KN, Nyati KK, Singh SK, Singh AK, Paliwal VK, *et al.* Association of MMP-2 and MMP-9 with clinical outcome of neurocysticercosis. Parasitology 2011;138:1423-8.
- 29. Alvarez JI, Teale JM. Evidence for differential changes of junctional complex proteins in murine neurocysticercosis dependent upon CNS vasculature. Brain Res 2007;1169:98-111.
- 30. Alvarez JI, Teale JM. Multiple expression of matrix metalloproteinases in murine neurocysticercosis: Implications for leukocyte migration through multiple central nervous system barriers. Brain Res 2008;1214:145-58.
- 31. Nguyen JH, Yamamoto S, Steers J, Sevlever D, Lin W, Shimojima N, *et al.* Matrix metalloproteinase-9 contributes to brain extravasation and edema in fulminant hepatic failure mice. J Hepatol 2006;44:1105-14.
- 32. Wilczynski GM, Konopacki FA, Wilczek E, Lasiecka Z, Gorlewicz A, Michaluk P, *et al.* Important role of matrix metalloproteinase 9 in epileptogenesis. J Cell Biol 2008;180:1021-35.
- 33. Van Acker L, Toribio L, Chachage M, Zeng H, Devleesschauwer B, Garcia HH, *et al.* Accuracy of immunological tests on serum and urine for diagnosis of *Taenia solium* neurocysticercosis: A systematic review. PLoS Negl Trop Dis 2024;18:e0012643.
- 34. Carpio A, Campoverde A, Romo ML, García L, Piedra LM, Pacurucu M, *et al.* Validity of a PCR assay in CSF for the diagnosis of neurocysticercosis. Neurol Neuroimmunol Neuroinflamm 2017;4:e324.
- 35. Yera H, Dupont D, Houze S, Ben M'rad M, Pilleux F, Sulahian A, *et al.* Confirmation and follow-up of neurocysticercosis by real-time PCR in cerebrospinal fluid samples of patients living in France. J Clin Microbiol 2011;49:4338-40.
- 36. Gupta RK, Awasthi R, Garg RK, Kumar N, Gupta PK, Singh AK, et al. T1-weighted dynamic contrast-enhanced MR evaluation of different stages of neurocysticercosis and its relationship with serum MMP-9 expression. AJNR Am J Neuroradiol 2013;34:997-1003.

How to cite this article: Raj N, Yadav M, Sen M, Das A, Agarwal J, Singh AK. Observation of matrix metalloproteinase-9 levels in patients with neurocysticercosis at a tertiary care super specialty institute in North India. J Lab Physicians. doi: 10.25259/JLP_206_2024